



Pierre FAJADET

F, 34 ans

Cl: pneumopathies à répétition toujours LID,
depuis 2001, pas de TDM

Pas de tabagisme

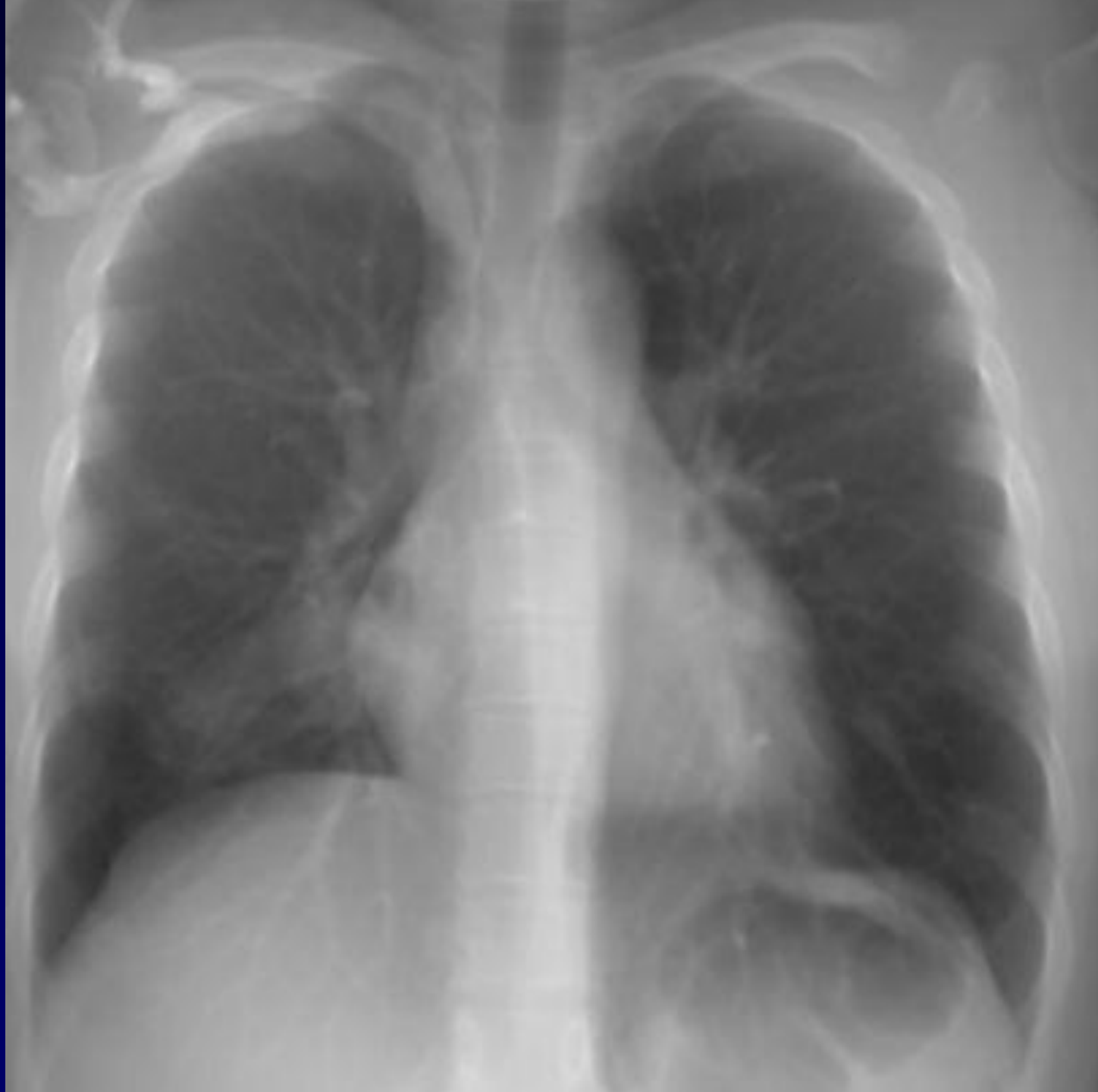

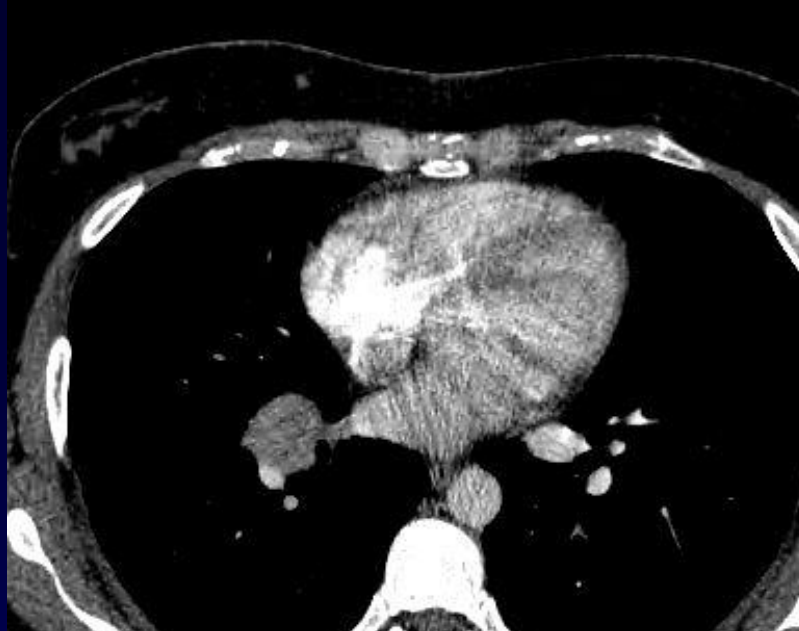

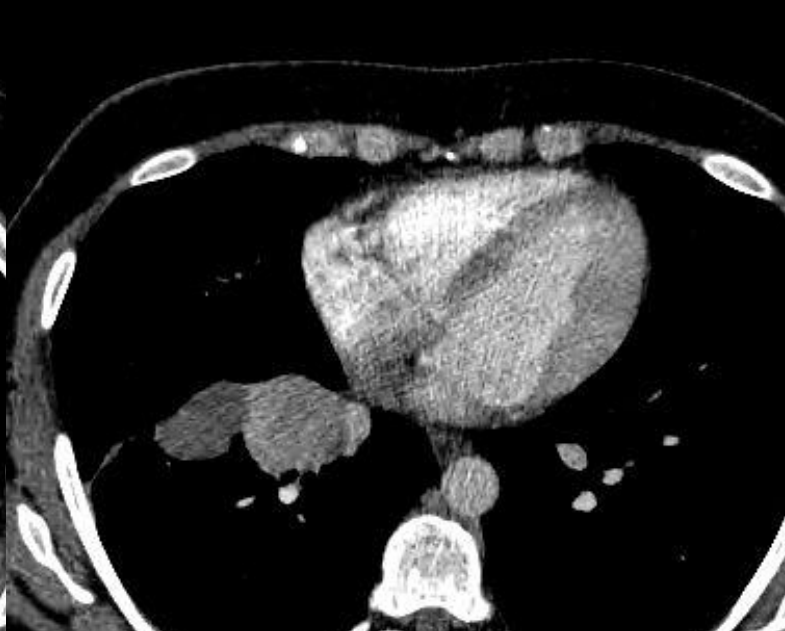

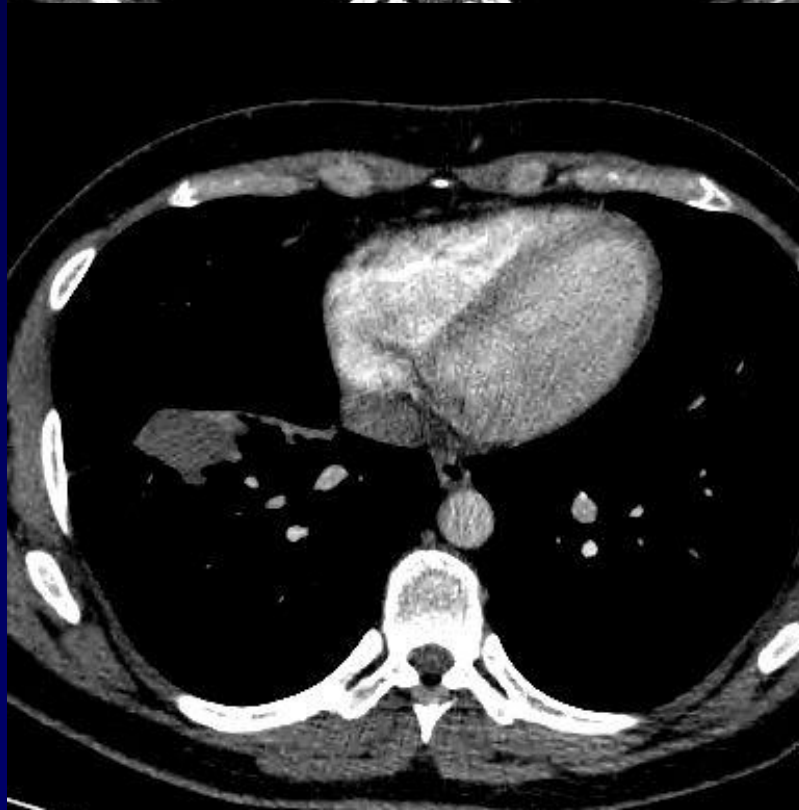

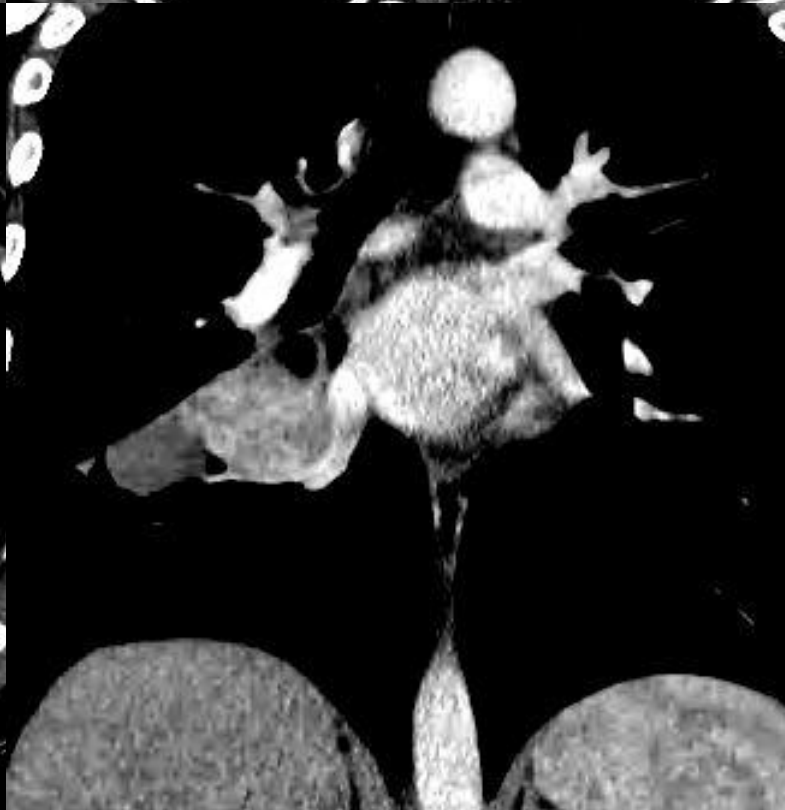

EFR sub normale









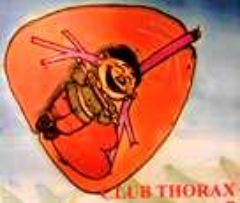

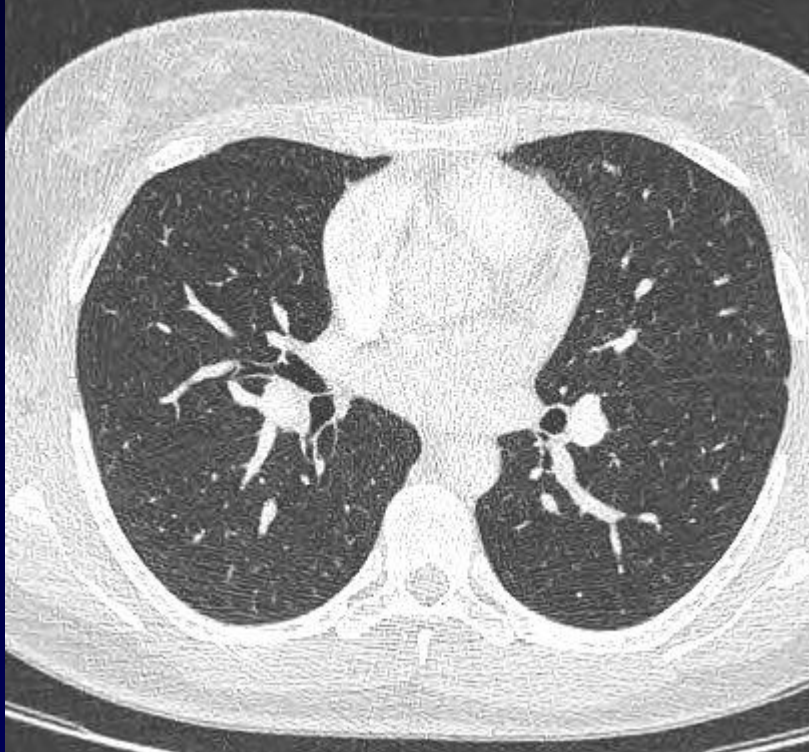

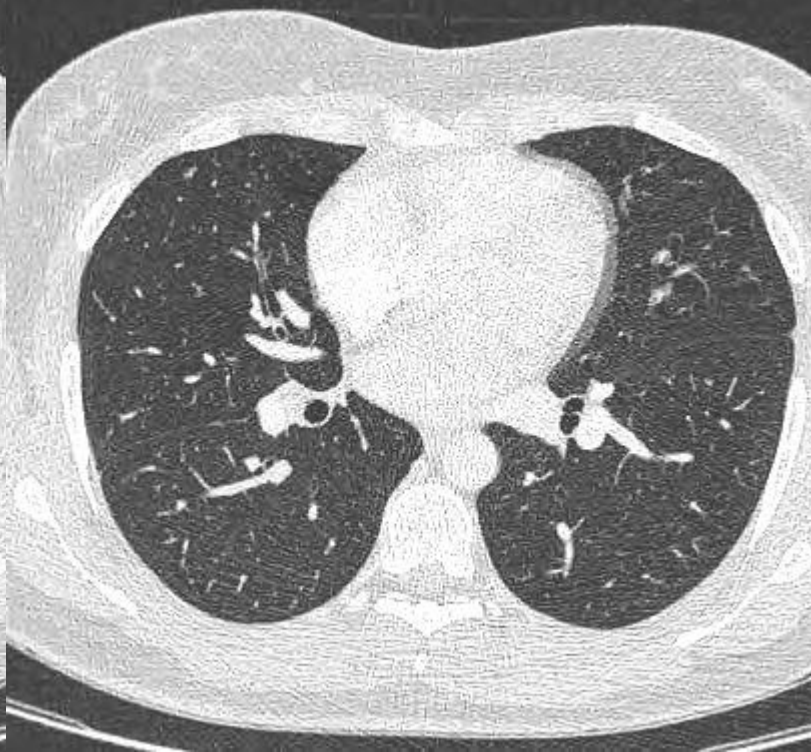

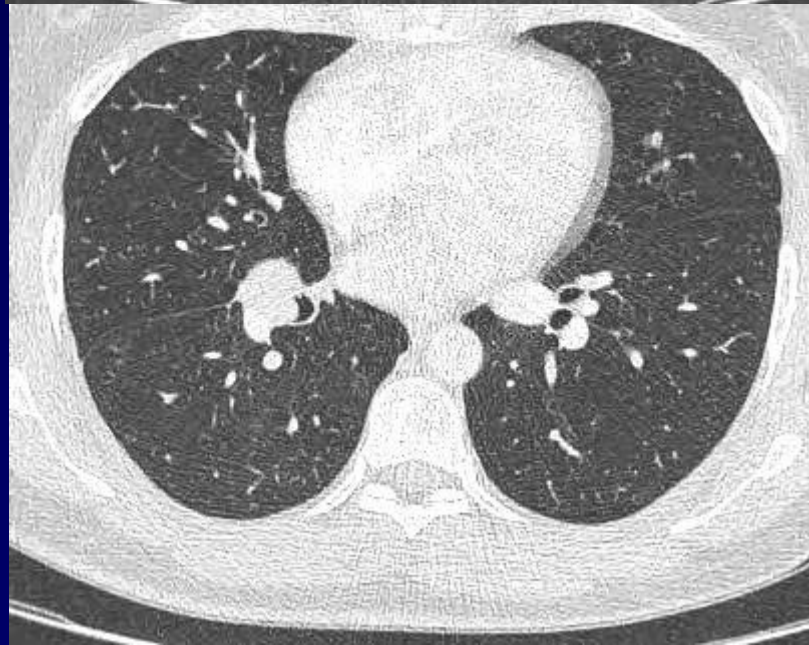

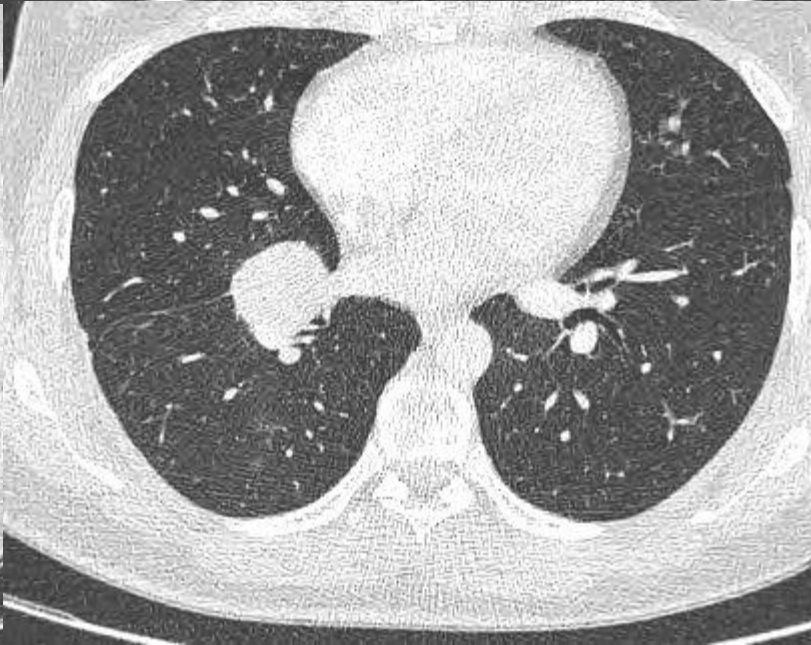



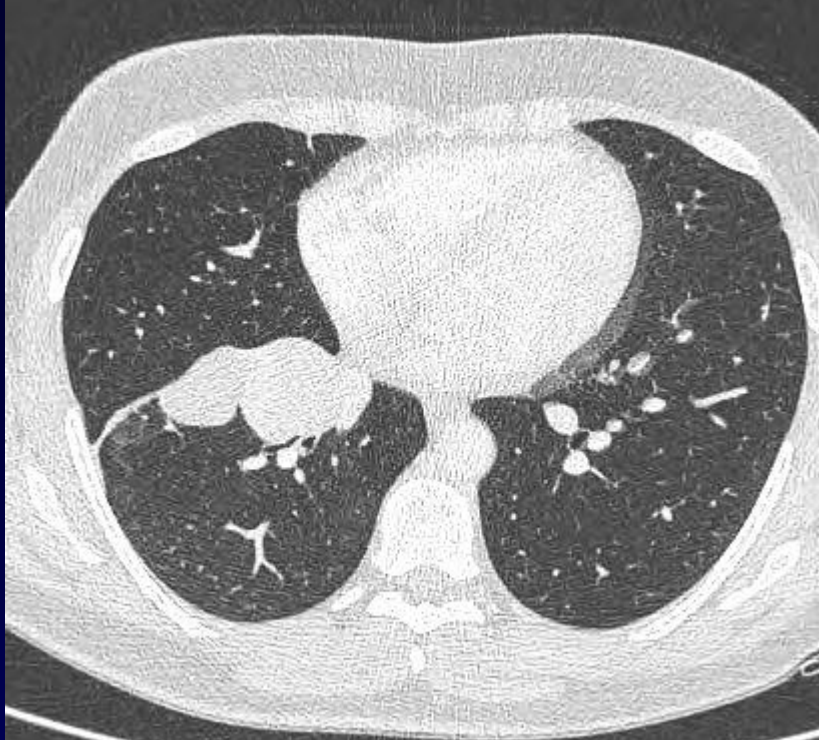

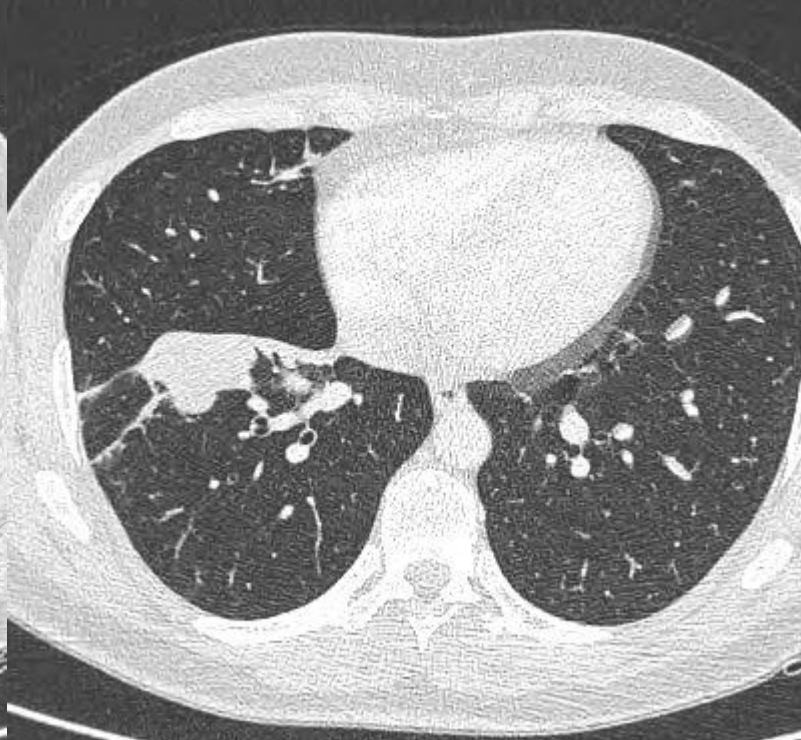

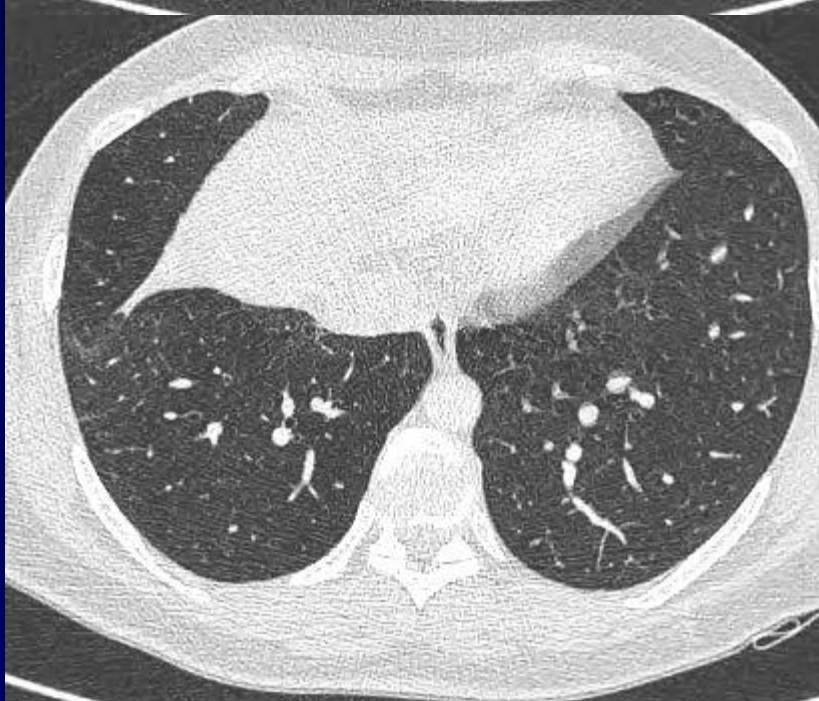

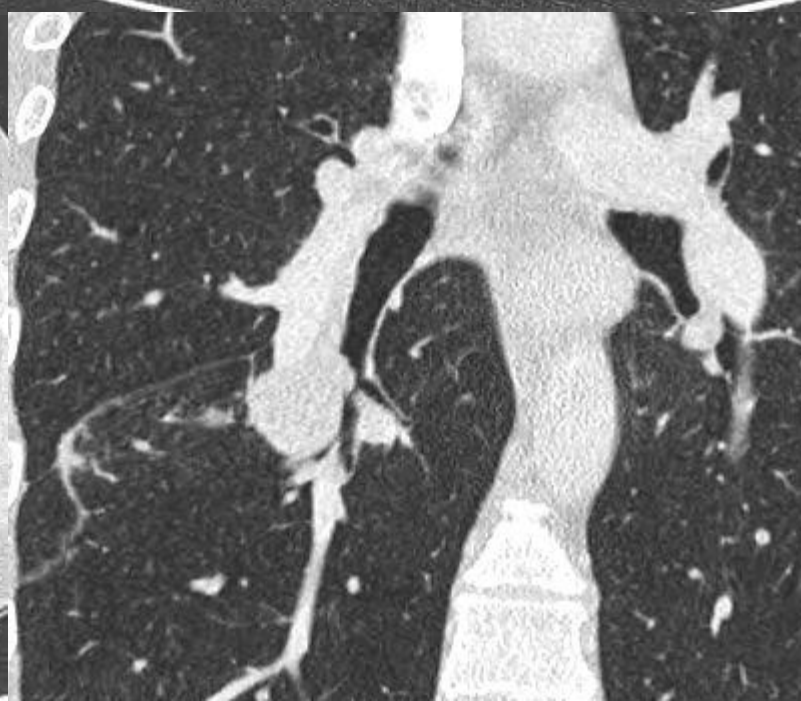



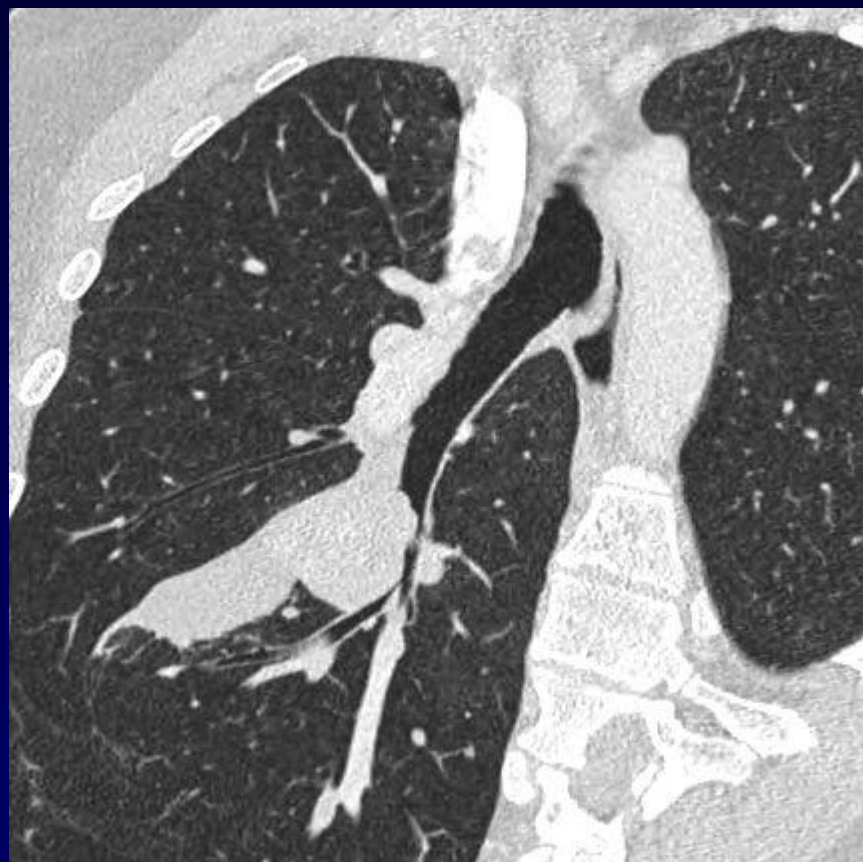

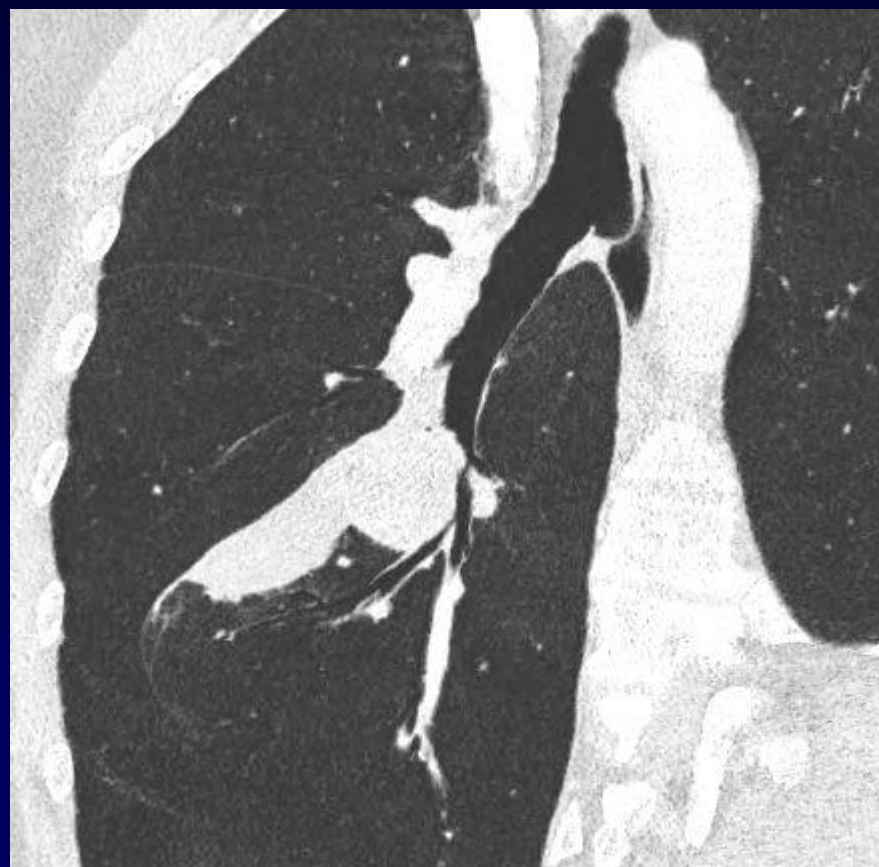

Diagnostic ?



Diagnostic

**Tumeur carcinoïde du LID de bas
grade avec bronchocèle B8D**

Lobectomie inférieure droite